# Introduction to Neurosurgical Subspecialties:

### Vascular and Endovascular Neurosurgery

Brian L. Hoh, MD<sup>1</sup> and Gregory J. Zipfel, MD<sup>2</sup>
<sup>1</sup>University of Florida, <sup>2</sup>Washington University



THE SOCIETY OF NEUROLOGICAL SURGEONS

# Vascular Neurosurgery

- Vascular neurosurgeons treat patients with:
  - Cerebral aneurysms
  - Brain and spinal AVMs
  - Dural AVFs
  - Cavernous malformations
  - Intracerebral hemorrhage
  - Ischemic stroke / Carotid stenosis



# Vascular **Neurosurgery**

- Fellowship not required, but some neurosurgeons opt for further specialized training in open vascular surgery via fellowship
- Frequently combined with specialized training in endovascular neurosurgery
- While neurosurgeons only can do open intracranial vascular surgery, radiologists and neurologists can also do fellowship training in endovascular treatment



45 yo female with incidental MCA aneurysm

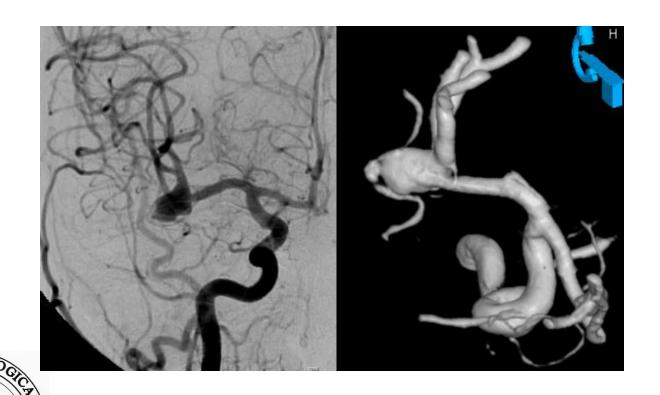

THE SOCIETY OF NEUROLOGICAL SURGEONS

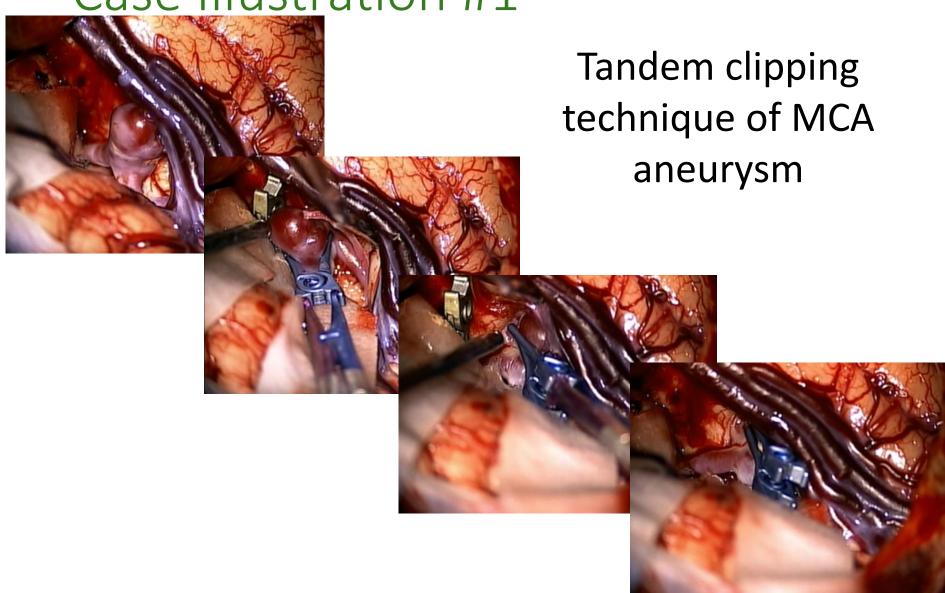

• 15 yo male with seizure; left MCA aneurysm

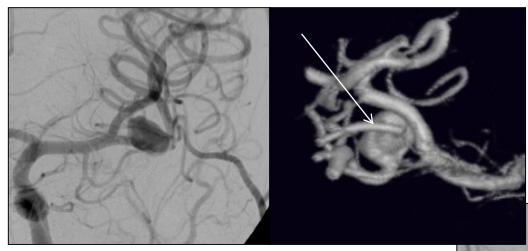

Large fusiform left MCA aneurysm incorporating frontal M2 branch (arrow)

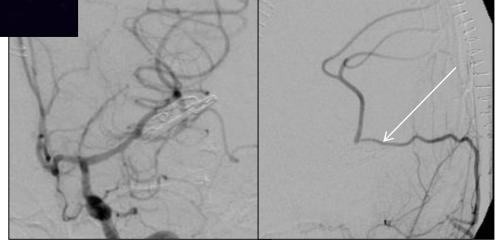

STA-MCA bypass (arrow) + aneurysm clipping

 70 yo female with enlarging giant left MCA aneurysm s/p previous coiling

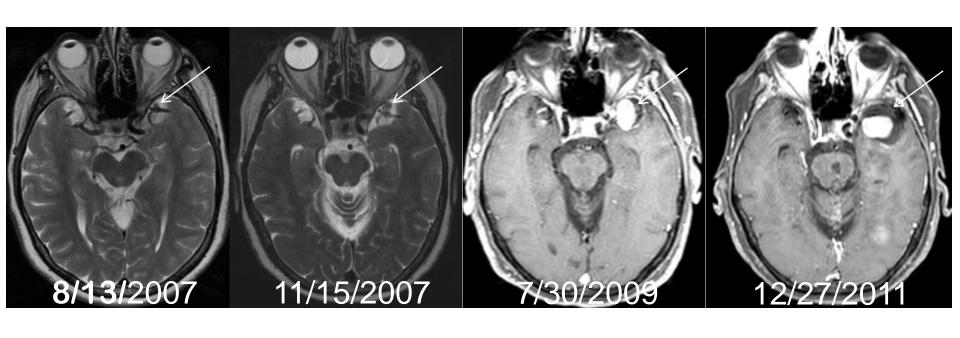

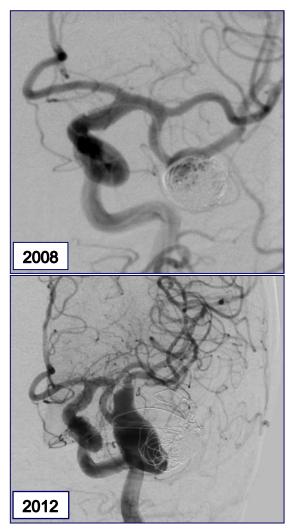

Recurrent giant left MCA aneurysm s/p coiling

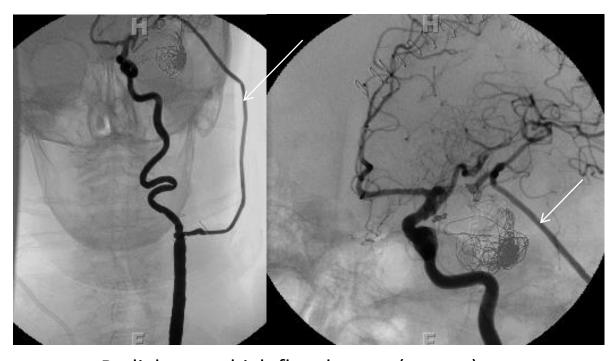

Radial artery high flow bypass (arrows) + aneurysm trapping

 12 yo girl presents with headache, nausea, vomiting, ataxia, lethargy, and right hemiparesis;
 Brainstem cavernous malformation on MRI

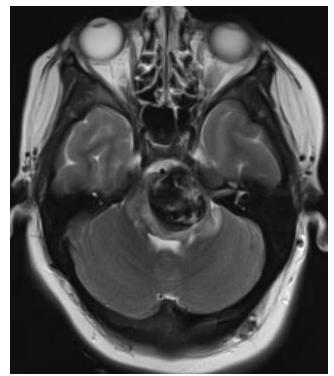

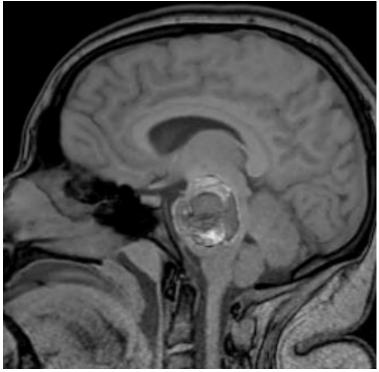

 Subtemporal craniotomy + petrosectomy for resection of brainstem cavernous malformation

Post-op MRI

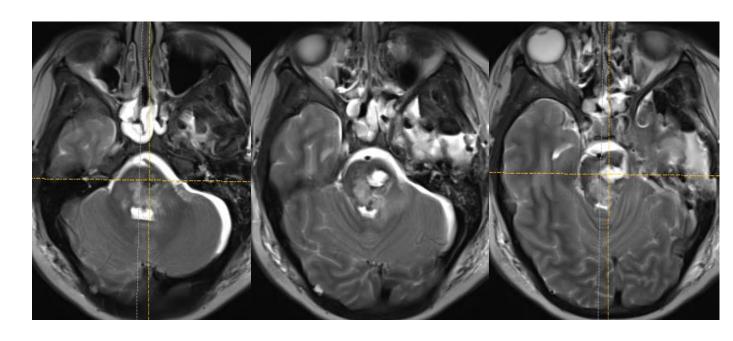



THE SOCIETY OF NEUROLOGICAL SURGEONS

- Endovascular neurosurgeons treat patients with:
  - Cerebral aneurysms
  - Vasospasm
  - Brain and spinal AVMs
  - Dural AVFs
  - Ischemic stroke
  - Carotid stenosis
  - Tumors
  - Head and neck bleeding



- Neurosurgeons, neurologists, and neuroradiologists can specialize in endovascular
- Fellowship is typically required



Case Illustration #1

 67 year old woman with SAH from ruptured basilar tip aneurysm

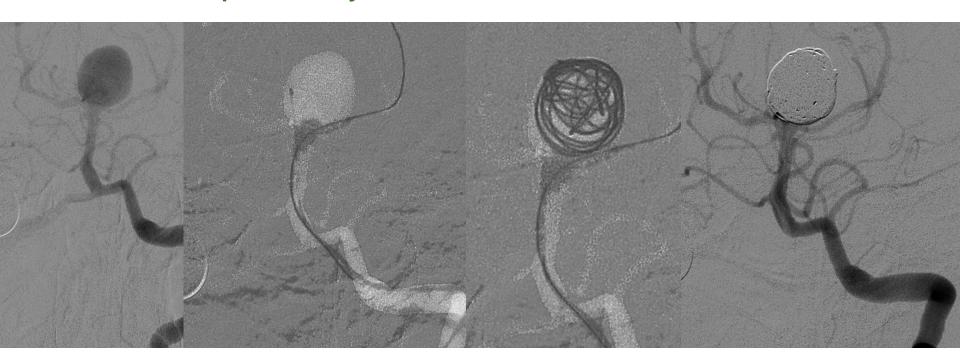

- 69 year old woman with left CN3 palsy
- Treated with Pipeline stent, left CN3 palsy resolved

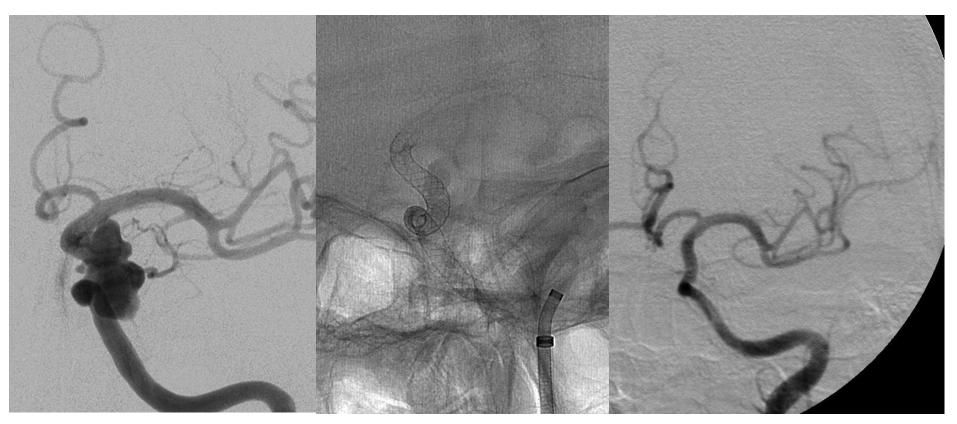

- Patient POD#5 s/p clipping of ruptured right MCA aneurysm develops left hemiparesis
- Balloon angioplasty

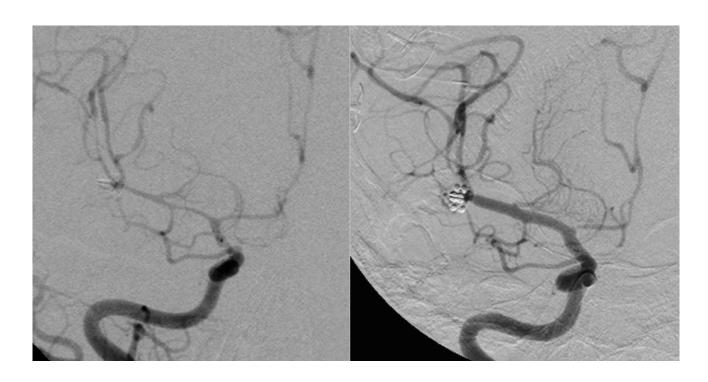

#### Case Illustration #4

 59 year old woman with ischemic stroke presenting with left facial droop, left hemiparesis, dysarthria

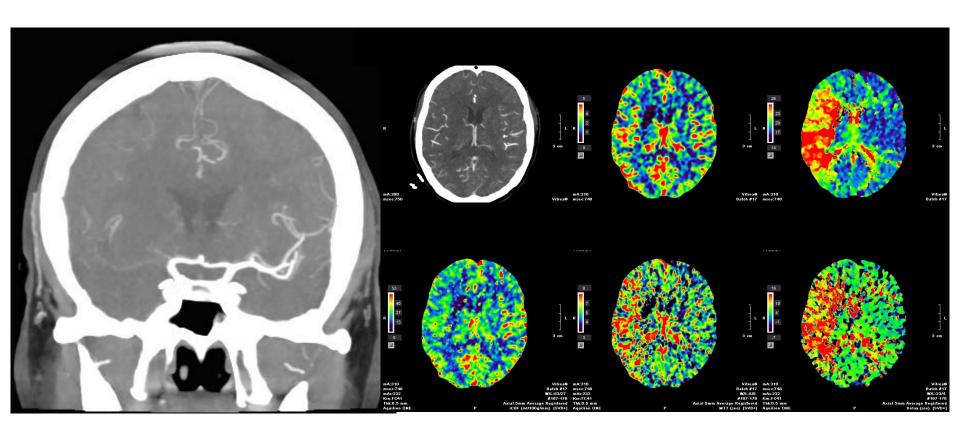

Case Illustration #4

Endovascular embolectomy

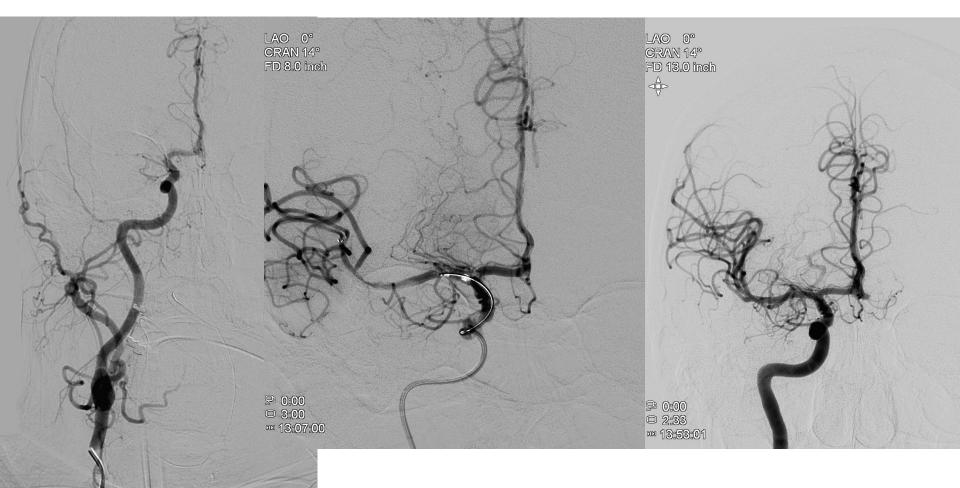

#### Case Illustration #5

 68 year old man s/p neck surgery and radiation therapy for neck cancer, now with TIAs of right

hemiparesis

Angioplasty and stenting

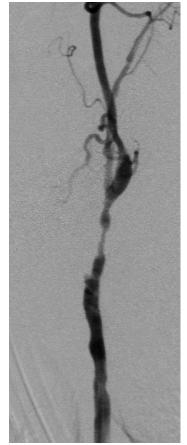

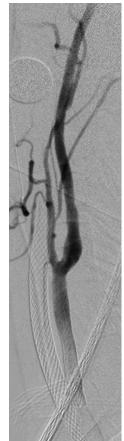

#### Conclusions

- Vascular neurosurgery is an large and intensive subspecialty of neurosurgery
- Vascular patients can be extremely critically ill
- Endovascular techniques are an indispensable part of vascular neurosurgery
- Fellowship training is required for endovascular privileges.
- While not required, many surgeons do opt for further fellowship training for open vascular surgery as well